

Management of life-threatening hemoptysis in the ICU

Ananth V. Charya¹, Van K. Holden², Edward M. Pickering²

¹Division of Pulmonary and Critical Care Medicine, University of Maryland Medical Center, Baltimore, MD, USA; ²Division of Pulmonary and Critical Care Medicine, Section of Interventional Pulmonology, University of Maryland School of Medicine, Baltimore, MD, USA *Contributions:* (I) Conception and design: All authors; (II) Administrative support: All authors; (III) Provision of study materials or patients: None; (IV): Collection and assembly of data: All authors; (V) Data analysis and interpretation: All authors; (VI) Manuscript writing: All authors; (VII) Final

approval of manuscript: All authors.

Correspondence to: Edward M. Pickering, MD. Division of Pulmonary and Critical Care Medicine, 110 S. Paca Street 2nd Floor, Baltimore, MD 21201, USA. Email: epickering@som.umaryland.edu.

Abstract: Life-threatening hemoptysis is commonly encountered in the ICU and its management can be challenging even for experienced clinicians. Depending on the etiology and severity, one can tailor the treatment modality and therapeutic intervention(s). The grading of severity of hemoptysis varies greatly in the literature; however, unlike hemorrhage in other scenarios, small amounts of blood can significantly impair oxygenation and ventilation leading to cardiovascular collapse. Importantly, the initial evaluation and management should focus on airway and hemodynamic stabilization along with maintenance of oxygenation and ventilation. In this review, we discuss commonly encountered etiologies, vascular anatomy, diagnostic evaluation, and therapeutic interventions. We examine the evolving trends in etiologies of life-threating hemoptysis over the years. The role of flexible and rigid bronchoscopy as both a diagnostic and therapeutic modality is explored, as well as the use and indications of several bronchoscopic techniques, such as topical hemostatic agents, endobronchial tamponade, and tranexamic acid (TXA). In addition, we assess the use of multi-row detector computed tomography as the initial rapid diagnostic method of choice and its use in planning for definitive treatment. The efficacy and long-term results of bronchial artery embolization (BAE) are evaluated, as well as indications for surgical intervention. Furthermore, the importance of a multidisciplinary approach is emphasized. The necessary interplay between intensivists, consultative services, and radiologists is described in detail and an algorithmic management strategy incorporating the above is outlined. Given the complexity in management of life-threatening hemoptysis, this paper aims to summarize the available diagnostic and therapeutic methods and provide a standardized approach for the management of patients with this often difficult to treat condition.

Keywords: Hemoptysis; bronchoscopy; massive hemoptysis; life-threatening hemoptysis; multidisciplinary approach

Submitted Jan 20, 2020. Accepted for publication Apr 24, 2020. doi: 10.21037/jtd-19-3991 View this article at: http://dx.doi.org/10.21037/jtd-19-3991

Introduction

Hemoptysis, the expectoration of blood from the respiratory tract, can be challenging to manage for even the most experienced clinicians. The presentation varies, ranging from mild, blood-tinged mucus to serious and potentially life-threatening hemorrhage. A number of different etiologies exist, and the prevalence of each of these has shifted as medical and surgical therapies have advanced. A variety of techniques are used to treat life-threatening hemoptysis, including bronchoscopy, bronchial artery embolization (BAE), and surgical intervention. Ultimately, management of this condition requires a multi-disciplinary team approach, including ICU physicians (intensivists), radiologists, pulmonologists, interventional radiologists, and thoracic surgeons. Skilled coordination between these physicians is essential to optimize outcomes. This article provides a comprehensive review of the definition, etiology, clinical manifestations, and team management of lifethreatening hemoptysis in the ICU.

Definitions

Several descriptors for the degree of hemoptysis exist in the literature with massive as the most commonly used term for severe hemoptysis. The exact criteria for "massive" hemoptysis has not been standardized, with volumes of blood loss used to characterize the condition ranging from 100 mL in 24 hours to greater than 1 L over 48 hours (1,2). Others have argued that the severity of hemoptysis should be based not only on the amount of expectorated blood but also by the clinical context (3). This concept cannot be over-emphasized.

Calculating the volume of lost blood may be difficult and inexact. Given that the average anatomic dead space of the lung is approximately 150 mL, even a small to moderate volume of blood can quickly overwhelm the lung's ability to oxygenate and ventilate (4). In patients with chronic lung disease, the physiologic dead space is increased. Factors such as hemodynamic parameters, oxygenation, and underlying comorbid conditions should all factor into grading the severity of hemoptysis. Pre-existing heart failure, emphysema, or pulmonary hypertension may compromise the patient's ability to compensate for small volumes of bleeding in the tracheobronchial tree (5). Given the above, a reasonable definition of life-threatening hemoptysis may be any amount of bleeding that results in cardio-pulmonary dysfunction or failure, including hemodynamic compromise or inability to oxygenate and/or ventilate to sustain life.

Anatomy and pathophysiology

The pulmonary vascular supply consists of two distinct systems: the bronchial and pulmonary arteries. Ninetynine percent of blood flow to the lungs is provided by the pulmonary arteries, which participate in gas exchange. The bronchial arteries supply nutrients to the pulmonary system and do not interact directly with the alveolar units. Pulmonary and bronchial arteries interact via microscopic anastomoses (6). In the majority of cases, the left bronchial artery reliably originates from the proximal descending aorta, whereas the right bronchial artery occasionally arises from the aorta but more commonly shares its origin with an intercostal artery (6). Many pathological pulmonary conditions can alter the anatomy of the bronchial arterioles, which can increase the risk of rupture and subsequent pulmonary hemorrhage. Pulmonary hypertension, chronic infection, bronchiectasis, and vasculitis can all create an environment that shifts blood flow from the pulmonary arteries to the bronchial circulation, leading to hypertrophy, hypervascularization, and collateral vessel formation (6). The source of bleeding in 90% of cases of life-threatening hemoptysis is the bronchial arteries, with the remaining 10% of cases originating from a pulmonary artery (PA) or an unidentified source of bleeding (7).

Epidemiology and etiology

Mortality rates from massive or life-threatening hemoptysis range widely and can be as high as 50-100% (8). Hemoptysis cases predominantly involve adults, with males being more than twice as likely to be affected (9-12). Hemoptysis has both geographical and seasonal variance, with prevalence rates ranging from 0.2% to 14% (11-13). Seasonally, the incidence of hemoptysis cases has a bimodal distribution, with most occurring during spring and late fall (11,14). Garcia-Olivé et al. performed a retrospective review of patients presenting with life-threatening hemoptysis to a tertiary care hospital between 2007 and 2011 and examined the influence of influenza and climactic parameters. Hemoptysis cases peaked in April and November and were associated with lower mean temperature and with increased influenza activity. It may be inferred that climactic factors predisposing individuals to respiratory tract infections can increase the risk of hemoptysis in patients with underlying lung pathology.

The causes of hemoptysis are diverse and range from infectious to malignant to iatrogenic etiologies (*Table 1*). Globally, tuberculosis is the most common cause due to its prevalence in developing nations, while malignancy is the underlying origin in most cases in developed countries (12,13,15,16). As medical treatments have advanced, the prevalence of various etiologies of hemoptysis has shifted. In a prospective observational study of 67 patients with life-threatening hemoptysis by Crocco *et al.*, the major underlying condition was tuberculosis (49%) with bronchogenic carcinoma present in a small percentage of patients (8%) (8). More recently, in a retrospective review of 167 patients by Vanni *et al.*, lung malignancy was the source of hemoptysis in 19% of cases, while tuberculosis was rare (4%) (17) (*Table 2*).

Journal of Thoracic Disease, Vol 13, No 8 August 2021

Table 1 Causes of hemoptysis	_ Table 1 (Continued)
Infectious	Injury-related
Tuberculosis	Pulmonary artery injury from catheter placement
Bronchitis	Direct trauma
Necrotizing pneumonia	latrogenic (biopsy-related, bronchoscopy)
Mycetoma	Hematologic
Lung abscess	Primary and acquired coagulopathy
Septic emboli	Platelet disorders
Parasitic infection (echinococcal cyst, paragonimiasis)	Autoimmune
Neoplasm	Granulomatosis with polyangiitis
Bronchogenic carcinoma	Anti-glomerular basement membrane disease
Pulmonary metastases	Behcet's disease
Endobronchial tumor	Mixed connective tissue disease
Sarcoma	Systemic lupus erythematosus
Pulmonary	Anti-phospholipid syndrome
Bronchiectasis	Henoch-Schonlein purpura
Cystic fibrosis	Cryoglobulinemia
Lymphangioleiomyomatosis	Other
Diffuse alveolar hemorrhage	Cryptogenic
Vascular/cardiac	Foreign body aspiration
Bronchial artery aneurysm	
Pulmonary artery aneurysm	
Pulmonary embolism	Other infectious causes may be a source of hemoptysis. In a review of 148 patients presenting with hemoptysis, the
Pulmonary hypertension	leading causative diagnosis was bronchitis (27%), followed
Arteriovenous fistula	by tuberculosis (7%), pneumonia (5%), and aspergilloma

Bronchovascular fistula

Pulmonary edema

Hereditary hemorrhagic telangiectasias

Other congenital vascular malformation

Drug induced

Bevacizumab

Anticoagulants/antiplatelet

Volatile solvent

Trimellitic anhydride

Crack cocaine

Nitrofurantoin

Table 1 (Continued)

Other infectious causes may be a source of hemoptysis. In a review of 148 patients presenting with hemoptysis, the leading causative diagnosis was bronchitis (27%), followed by tuberculosis (7%), pneumonia (5%), and aspergilloma (1%) (18). Recurrent infection or its sequelae, such as bronchiectasis, can create chronic inflammation, which can lead to hyperemia of the mucosa, hypervascularity of the bronchial arteries, and the promotion of angiogenic growth factors that increase the number and size of bronchopulmonary anastomoses (6,19). Aspergillus species may colonize cavitary or cystic spaces due to prior pulmonary disease (i.e., tuberculosis or recurrent pneumonia), thus forming an aspergilloma that may erode into nearby bronchial vessels and cause hemoptysis.

Vascular malformations, both hereditary and nonhereditary, may result in significant hemoptysis. Examples include pulmonary arteriovenous malformations, PA pseudoaneurysms (PAP), PA aneurysms (PAA), and aortobronchial fistulae (20-24). Hereditary hemorrhagic

Author Year Author					Bronchitis or		Vascular	Autoimmune or	
parterits	•	Tuberculosis	Bronchiectasis	Aspergillosis	pneumonia	Cryptogenic	malformation	0)	Other
Abdulmalak et al.* 2015 16,713	3 17.8	2.5	6.9	1.2	23.1	48.9	0.2	0.2	21.9
Hirshberg <i>et al.</i> 1997 208	19	1.4	20	I	34	œ	I	2	7
Fartoukh <i>et al.</i> [#] 2012 1,087	17	25	20	9	I	18	5	I	15
Chan <i>et al.</i> 2009 251	8.4	41.8	31.9	4.4	4.8	3.2	0.8	I	2.8
Bhalla <i>et al.</i> 2017 64	6.25	65	9.3	1.56	10.7	I	I	1.56	С
Johnston <i>et al.</i> 1989 147	19	7	٢		42	с	с	-	23
Vanni <i>et al.</i> 2018 197	19	4	11	I	27	31	I	I	7
Ong and Eng 2003 29	9	10	61	9	I	I	I	I	6
Valipour <i>et al.</i> ^{&} 2005 76	35	23	8.5	I	I	16	7	I	10.5

telangiectasia (HHT), also known as Osler-Weber-Rendu syndrome, is associated with the progressive development of arteriovenous vascular malformations (AVMs). The most commonly affected sites are cutaneous; however, patients may present with AVMs of the gastrointestinal tract, brain, and lungs (25). Ference et al. conducted a retrospective review of 159 patients with HHT referred for embolotherapy of pulmonary AVMs (PAVM); eleven patients (8%) with HHT and PAVMs experienced massive hemoptysis (23). Pulmonary artery pseudoaneurysm (Figure 1) formation may be associated with a number of diseases, including bronchiectasis, tuberculosis, chronic obstructive pulmonary disease, silicosis, progressive massive fibrosis, mycetoma, and hyper-IgE (Job's) syndrome (21,22). Sbano et al. identified a 10% incidence of PAP in patients with massive hemoptysis who underwent BAE.

Hemoptysis is commonly associated with thoracic malignancies. Tumors within the chest can lead to hemoptysis in several ways, including neo-vascularization within the mass, tumor necrosis, erosion into the central airways and surrounding vessels, and cavitation of the mass (26). Squamous cell carcinoma, in particular, seems to be most associated with the risk of hemoptysis. Razazi et al. prospectively analyzed 125 patients with non-small cell lung cancer (NSCLC) who presented with hemoptysis from 1995 to 2010. Fifty-two percent of these patients had an underlying diagnosis of squamous cell carcinoma, while 31% had a diagnosis of adenocarcinoma. The majority of bleeding arose from within the lesions themselves. Significant risk factors associated with hemoptysis in the setting of lung malignancy included advanced stage and centrally located lesions. Overall, NSCLC accounted for 11% of hemoptysis-related ICU admissions (27).

Several autoimmune diseases can manifest with diffuse alveolar hemorrhage (DAH), occasionally leading to life-threatening hemoptysis. Examples include the antineutrophil cytoplasmic antibody (ANCA)-related vasculitides, anti-basement membrane disease, and systemic lupus erythematosus (SLE). Within a case series of patients with autoimmune-related DAH, granulomatosis with polyangiitis (GPA) was the most common diagnosis (36%), followed by microscopic polyangiitis (33%), SLE (24%), and eosinophilic granulomatosis with polyangiitis (EGPA) (5%). Seventy-seven percent of patients presented with hemoptysis, and 66% had moderate bleeding (28).

The cause of hemoptysis can be iatrogenic due to an invasive procedure or adverse effect from medications

 Table 2 Etiologies of hemoptysis in recent studies

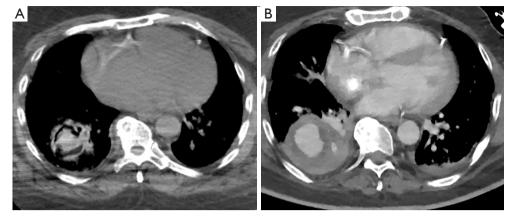

Figure 1 CT of a patient presenting with life-threatening hemoptysis requiring intubation. (A) Non-contrast CT with an RLL mass-like density read as a cavitary mass, likely source of hemoptysis. (B) CTA showing a large RLL pseudoaneurysm. CT, computed tomography; RLL, right lower lobe; CTA, computed tomography angiography.

and chemotherapy. Bronchoscopy is considered a lowrisk procedure but can be associated with bleeding, especially in patients with thrombocytopenia or coagulation disorders. Despite this, the risk remains low. In a subset of thrombocytopenic bone marrow transplant patients undergoing bronchoscopy, bleeding occurred in only 3% of patients (29). The acceptable threshold for platelets is 50,000 per microliter for transbronchial biopsies (30). Bevacizumab, a vascular endothelial growth factor inhibitor used for treatment of NSCLC, can be associated with life-threatening hemorrhage, especially in squamous cell histology (31,32). In addition, certain immunosuppressive medications, including sirolimus, can be associated with DAH and hemoptysis in the transplant population (33,34). More recently, the increasing use of extracorporeal membrane oxygenation has been associated with the development of life-threatening pulmonary hemorrhage, which can complicate the need for systemic anticoagulation (35).

In some cases, the source of bleeding in patients presenting with hemoptysis remains unknown. The incidence of cryptogenic hemoptysis reported in the literature ranges from 7-25% (36,37). Angiographic factors associated with cryptogenic hemoptysis include bronchial artery dilation, hypervascularization, and increased bronchial-pulmonary shunting (38). Hemoptysis without an underlying diagnosis may be a harbinger for an undiagnosed thoracic malignancy. Within a cohort of 115 patients diagnosed with cryptogenic hemoptysis, 6% developed lung cancer during the follow-up period. The mean duration between initial presentation for hemoptysis and subsequent diagnosis of cancer was 17.3 months (39).

Initial management

The initial management of a patient presenting with life-threatening hemoptysis should focus on airway and hemodynamic stabilization and maintenance of oxygenation. Early management should include pulse-oximetric oxygenation saturation, hemodynamic monitoring, and administration of supplemental oxygen (7). Although asphyxiation remains the most likely cause of mortality, establishment of adequate vascular access, blood typing and crossmatch should be obtained in anticipation of possible transfusion or need for surgery.

Inasmuch as the clinical situation allows, a brief history and physical examination should be obtained. An underlying malignancy, prior tuberculosis exposure, history of autoimmune disease, underlying cardiopulmonary comorbidities, or current anticoagulation therapy may be useful information to help guide management and subsequent interventions. History may be useful for ruling out pseudohemoptysis, i.e., gastrointestinal bleeding or epistaxis. Visualization of coffee-ground emesis or physical exam findings of chronic liver disease, gingivitis, or nasopharyngeal mucosal ulcerations may be clues that point to a source of bleeding other than the tracheobronchial tree (40). Subsequently, laboratory testing including complete blood count and coagulation panel should be obtained, along with a chest X-ray. A complete blood count may be useful for identifying thrombocytopenia as a contributor to ongoing hemoptysis. A chest X-ray can demonstrate a site of the bleed; however, its sensitivity for detecting the laterality of bleeding varies widely from 32%

5144

to 80% (41).

If the patient is unable to maintain oxygenation or ventilation, has impaired mentation, or inability to expectorate, then endotracheal intubation should be considered, ideally in conjunction with early bronchoscopy. The patient should be intubated preferably with a large diameter endotracheal tube, 8.5 to 9 mm for men and 8.0 to 8.5 mm for women (5). This will facilitate passage of therapeutic bronchoscopes as well as endobronchial blockers. Placing the patient in the lateral decubitus position with the affected lung down can prevent aspiration of blood into the unaffected lung. If the site of bleeding is able to be lateralized, then selective mainstem intubation of the unaffected lung can be attempted bronchoscopically after endotracheal intubation. In the case of selective intubation of the right lung, there is a risk of obstruction of the right upper lobe by the endotracheal tube, which can be problematic in patients with limited pulmonary reserve. Selective endobronchial intubation also prevents access to the affected lung for further bronchoscopic intervention (42, 43).

Pulmonary isolation can also be accomplished by insertion of a double-lumen endotracheal tube (DETT), which provides ventilation to the unaffected lung and allows limited passage of instruments into the affected lung. The insertion of a DETT, however, can be technically difficult and requires an experienced operator for successful placement. In a study by Campos et al. examining the placement of DETT in the operating room by anesthesiologists with limited thoracic experience, there was a 36% failure rate (44). The rate of unsuccessful placement may be even higher in a critically-ill patient. In addition, the small lumens of a DETT prevent the use of therapeutic bronchoscopy, which impairs the practitioner's ability to clear blood and clots from the airway. In a survey eliciting clinicians' perspectives regarding the management of hemoptysis, only 7% of physicians advocated for the initial insertion of a DETT (44). Given the technical challenges of placing a DETT and subsequent inability to perform airway clearance or bronchoscopic therapeutics, intubation with a single lumen endotracheal tube is the recommended management strategy. Endobronchial blockers (EBB) may be used to selectively isolate the affected lung of the bleeding segment. Commonly used blockers include the Arndt endobronchial blocker (Cook® Medical), Cohen Tip Deflecting endobronchial blocker (Cook® Medical), Rusch EZ Blocker (Teleflex[®] Medical), and Fuji Uniblocker (Fuji Systems[®] Corporation) (Figure 2). These devices can be

bronchoscopically advanced through the ETT to occlude the affected lobe of the lung and are periodically deflated to evaluate for hemostasis and to prevent airway injury.

EBB vary in size and mechanism for ensuring accurate placement in the affected airway (Table 3). It is important to consider both the size of the ETT and the outer diameter of the bronchoscope when placing these devices. The combined diameter of the EBB and bronchoscope should be less than the inner diameter of the ETT, ideally with a difference of at least 1 mm, but preferably 2 mm. For example, with an 8.0 ETT and a 7 French (2.3 mm) EBB, the outer diameter of the bronchoscope must be less than 5 mm, ideally less than 4 mm. Placement of both the EBB and bronchoscope within the ETT may lead to impairment in ventilation and oxygenation. If there is significant impairment in ventilation, the recommendation is to immediately deflate the balloon and withdraw both instruments. Additionally, measurement of the distance of both the ETT and EBB should be communicated to the respiratory therapists and nurses. A sudden decrease in ventilation and increase in peak pressures is indicative of balloon migration into the trachea by either EBB or ETT movement (Figure 3); thus, prior knowledge of the exact placement of these devices by all staff is critical.

Radiology and CT imaging

Chest radiography is the most common initial radiological test performed in the evaluation of life-threatening hemoptysis. It is easy to obtain, can help lateralize the site of bleeding, and, to some extent, depict underlying abnormalities that may provide clues to the etiology of bleeding (45). The use of computed tomography (CT) can provide higher resolution information regarding location of bleeding, pulmonary parenchymal abnormalities, and the anatomy and course of bronchial and pulmonary arteries with contrast-enhancement. Radiographically, hemoptysis can correlate with two major CT imaging signs in the lung parenchyma: ground-glass opacities and alveolar infiltrates (46). In a study comparing highresolution CT to conventional chest radiography and bronchoscopy among 57 patients presenting with hemoptysis, CT imaging identified abnormalities involving the airways in 88% of cases and the presumptive diagnosis in 63% of cases. When combined with bronchoscopy, the overall diagnostic yield of CT imaging increased to 81% (47). In a study by Revel et al. evaluating the role of CT imaging in the diagnosis of hemoptysis,

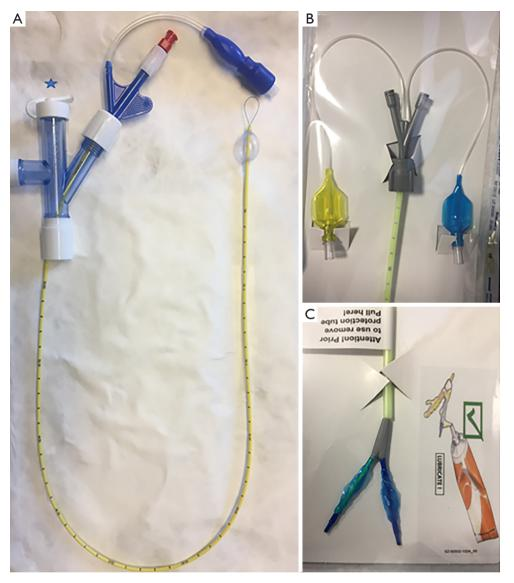

Figure 2 Two examples of commercially available endobronchial blockers. (A) Arndt endobronchial blocker through the proximal port that also allow for attachment to a ventilator circuit and passage of a bronchoscope (blue star). The distal end contains an occlusion balloon as well as a wire loop used to snare the bronchoscope to provide guidance during placement. (B) Proximal end of the Rusch EZ blocker with color-coded proximal balloon ports. (C) Bifurcated distal end of the Rusch EZ blocker with colored cuffs corresponding to the proximal ports allowing for selective mainstem occlusion.

CT imaging located the bleeding site and the cause of bleeding in 70% and 77% of cases, respectively (48). CT imaging requires stabilization of the patient and a secure airway as it involves transporting the patient to the CT scanner, which may delay obtaining timely images.

Multidetector row CT (MDCT) with contrast enhancement (angiography) provides a speedy and noninvasive method of acquiring high-resolution images of the lung parenchyma and a map of the thoracic vasculature, including the bronchial systemic, non-bronchial systemic, and pulmonary arteries. When compared to the gold standard of conventional angiography, MDCT has similar efficacy in visualizing the bronchial arteries (49). Images are acquired with a 16- or greater detector row scanner during a single breath hold through an area covering the thoracic inlet to just below the renal arteries. Phasing is an

5146

Charya et al. Management of life-threatening hemoptysis

Name	Manufacturer	Blocker Fr (mm)	Length (cm)	Minimum recommended ETT diameter (mm)	FOB outer diameter (mm)	Balloon volume (mL)	Placement mechanism
Arndt	Cook Medical	7.0	65	≥6	≤3.6	2–6	Guidewire loop snared on
endobronchial blocker		9.0	78	≥7.5	≤4.2	4–8	bronchoscope
Cohen endobronchial blocker	Cook Medical	9.0	65	≥7.0	≤4.2	6–9	Wheel mechanism allows for tip to be guided into target bronchus
Fuji uniblocker	Fuji Systems	5.0	40	≥4.5	-	3	Flexible blocker shaft allows
	Corporation	9.0	66.5	≥8.0	-	8	for control of proximal tip for placement guidance
Rusch EZ blocker	Teleflex	7.0	75	≥7.0	3.2-4.2	-	"Y-shaped" tip sits at carina

Table 3 Endobronchial blockers

Fr, French; ETT, endotracheal tube; FOB, fiberoptic bronchoscope.

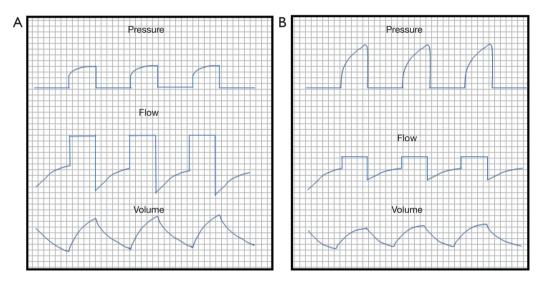

Figure 3 Representative waveforms demonstrating endobronchial blocker migration. (A) Normal waveforms; (B) elevated peak pressures and decreased tidal volumes associated with tracheal migration of the endobronchial blocker.

important consideration for image acquisition; scanning should start after a 6 to 18 second delay or at a threshold of 100–120 Hounsfield units within the descending thoracic aorta (50-52). Reconstructive techniques such as two-dimensional maximum intensity projection (MIP), three-dimensional volumetric, and shaded surface display reformatted images can provide further information on the paths of culprit vessels and serve as a useful planning tool for BAE. Additionally, electrocardiographic synchronization during scanning increases spatial resolution and decreases artifact (53).

Bronchoscopic methods

Bronchoscopy is an essential intervention for the management of life-threatening hemoptysis (*Table 4*). It can be used for both diagnostic and therapeutic purposes and can be done rapidly at the bedside in the ICU setting. Bronchoscopy can aid in lateralizing the site of bleed, but its sensitivity in determining the cause of bleeding is low (8%) (48). Some controversy exists in the literature regarding the timing and use of bronchoscopy for evaluation of hemoptysis prior to CT imaging or

Table 4 Bronchoscopic methods to manage severe hemoptysis

Topical therapies
Cold saline irrigation
Epinephrine
Vasopressin
Thrombin-fibrinogen complex
Tranexamic acid
Oxidized regenerated cellulose
Endobronchial therapies
Fogarty balloon tamponade
Endobronchial blocker
Silicone spigots
Thermal ablative technique (laser, APC, cryotherapy)
Double lumen endotracheal intubation
APC, argon plasma coagulation.

BAE (54,55); however, in the setting of life-threatening hemoptysis, bronchoscopy provides valuable therapeutic options for temporizing the bleeding prior to definitive management. Importantly, bronchoscopy is useful for suctioning of blood and clots from the unaffected lung in order to improve gas exchange. Regarding the timing of initial bronchoscopy for hemoptysis, 84% of pulmonologists prefer bronchoscopy immediately or within the first 24 hours (56).

Both rigid and flexible bronchoscopy can be used to evaluate and treat life-threatening hemoptysis. Rigid bronchoscopy affords better access to the tracheobronchial space and allows the passage of large instruments for suctioning and selective ventilation; however, it is more technically challenging and cannot be easily done at the bedside. Only 17% of pulmonologists prefer rigid bronchoscopy as the initial bronchoscopic procedure for life-threatening hemoptysis (56). In a life-threatening or emergent scenario, flexible bronchoscopy is likely the more efficient and easily accomplished bronchoscopic procedure as it often requires less coordination such as the mobilization of an operating room.

Cold saline irrigation is frequently used as a topical therapy to mitigate intra- and post-procedural endobronchial bleeding and can be used as a temporizing measure during management of life-threatening hemoptysis. Conlan and Hurwitz described the use of cold saline irrigation (>600 mL in 24 hours) in the management of 12 patients presenting with life-threatening hemoptysis. All 12 patients underwent urgent rigid bronchoscopy, and the affected lung was lavaged with normal saline at 4 degrees Celsius in 50 mL aliquots. The average volume of saline used prior to cessation of bleeding was 500 mL. The sole adverse effect was transient sinus bradycardia. Twenty-five percent of patients underwent definitive surgical treatment, and all patients remained free of hemoptysis at the time of follow-up (57).

In addition to cold saline, topical hemostatic and vasoactive agents can be used as adjunct measures during lifethreatening hemoptysis. Vasopressin and its analogues have been shown to achieve hemostasis with both the intravenous and endobronchial routes (58,59). Desmopressin has been used for management of hemoptysis due to Leptospirosis and cystic fibrosis (60,61). Application of epinephrine diluted in normal saline can be used in conjunction with cold saline for endobronchial bleeding and can be used for life-threatening hemorrhage (62). No standard dilution is described in the literature and dosages can range from 1 to 20 mL of 1:1,000 to 1:100,000 concentration. Patients should be carefully monitored for cardiac dysrhythmia or hemodynamic changes when using topical epinephrine. A maximum dose of 0.6 mg is suggested (63). In sources of bleeding that are visible endoscopically, use of argon plasma or laser photocoagulation can be used as treatment after bleeding has been controlled with topical therapies (64-67).

Fibrinogen-thrombin solution instillation into an affected segment or subsegment can provide short-term control of bleeding in severe hemoptysis. Tsukamoto et al. described a series of 33 patients presenting with hemoptysis treated with fibrinogen (19 patients) and fibrinogenthrombin (14 patients). Among a subset of individuals with severe hemoptysis (greater than 200 mL per episode), treatment with fibrinogen alone was very or somewhat effective in 50% of patients; however, the combination of fibrinogen-thrombin was very or somewhat effective in 100% of patients (68). de Gracia et al. conducted a prospective observational study of patients presenting with severe hemoptysis (150 mL over 12 hours) treated with fibrinogen-thrombin instillation. Immediate and longterm control of bleeding was achieved in 100% and 70% of patients, respectively (69). Several additional case reports describe cessation of bleeding in severe hemoptysis with use of fibrinogen solution in conjunction with tranexamic acid (TXA) (70).

TXA is a derivative of the amino acid lysine that inhibits

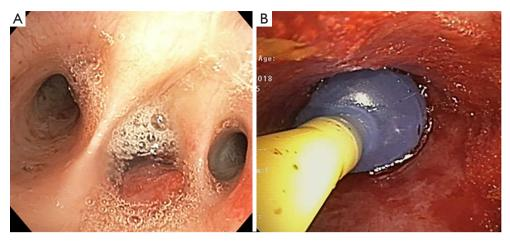

Figure 4 Placement of bronchial blocker. (A) Bronchoscopic image of thrombus extending from the RLL; (B) endoscopic image of a bronchial blocker with balloon inflated to occlude the RLL. RLL, right lower lobe.

the binding of plasminogen and its activators to fibrin, thus inhibiting fibrinolysis. TXA demonstrates reduced bleeding after administration during cardiac surgery, obstetric procedures, trauma, acute upper gastrointestinal bleeding, and hemoptysis (71-73). A 2016 Cochrane systematic review examined the role of TXA in the management of hemoptysis. Two randomized controlled trials (RCT) were identified, examining the effects of oral and intravenous TXA in 24 and 46 patients presenting with hemoptysis, respectively (74). Pooled results from the studies showed a significant reduction in bleeding time in patients receiving TXA as compared to patients receiving placebo; however, due to the limited number of studies and significant heterogeneity, there was insufficient evidence to recommend the use of TXA in hemoptysis (75). Bellam et al. conducted a single-blind, prospective RCT studying the effect of intravenous TXA in 66 patients with moderate to severe hemoptysis compared with control patients receiving normal saline. Use of TXA was associated with an improvement in the frequency and severity of hemoptysis as measured by visual analogue scale, but there was no significant difference between groups with regards to number of episodes per day and measured volume of hemoptysis (76).

Endobronchial instillation of TXA has been shown to be efficacious in treating hemoptysis (77,78). In a randomized, double-blind RCT comparing endobronchial instillation of TXA compared to epinephrine, there was no significant difference in mean time to achieving bleeding control (79). Additionally, nebulized/inhaled TXA has been used for moderate hemoptysis but not in patients with lifethreatening hemoptysis (80). A recently published large retrospective case-control study examined the effects of intravenous TXA in the treatment of hemoptysis. Using data derived from a Japanese inpatient database, hemoptysis patients receiving TXA were compared with control patients who were treated with conventional therapy. After propensity score matching, patients in the TXA group has significantly lower in-hospital mortality, significantly decreased length of hospital stay, and significantly lower total in-hospital healthcare costs (81).

A variety of techniques using endobronchial tamponade and occlusion exist for the management of life-threatening hemoptysis (Figure 4). Use of the Fogarty balloon in conjunction with flexible bronchoscopy to achieve temporary endobronchial tamponade has been welldescribed in the literature (82-84). Saw et al. described a series of 10 patients with life-threatening hemoptysis successfully managed by selective balloon catheter endobronchial tamponade (84). These catheters can be rapidly and safely left in place for 12-48 hours, with periodic deflation to prevent endobronchial pressure injury. Use of balloon catheters limits the ability to suction and may impede bronchoscopic view of bleeding; however, modified techniques using guidewire and snares to position catheters external to the bronchoscope may help to preserve the use of suction (85). Endobronchial occlusion with silicone spigots or stents (86,87) has been used for the treatment of life-threatening hemoptysis. The endobronchial Watanabe spigot (EWS) has previously been used for the treatment of pulmonary fistulae. Dutau et al. first described its use in the treatment of severe hemoptysis (88). In a retrospective

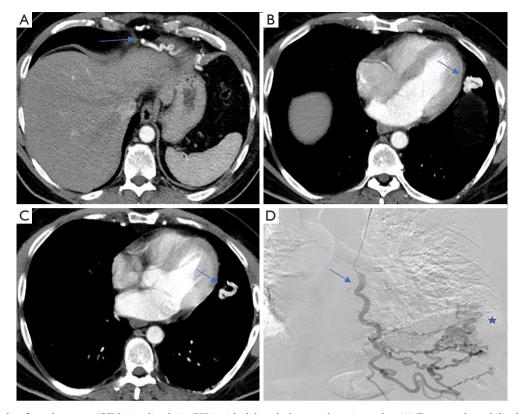

Figure 5 Example of a pulmonary AVM visualized via CTA with delayed phase and angiography. (A) Denotes the subdiaphragmatic course of the AVM with origin off the right internal mammary artery; (B) intrathoracic course of the AVM; (C) continuation of the AVM as it enters the lingula portion of the left lung; (D) conventional angiography illustrating the descending course of LIMA (blue arrow) with pulmonary AVM (blue star). AVM, arteriovenous vascular malformation; CTA, computed tomography angiography; LIMA, left internal mammary artery.

review of 9 patients with severe bleeding, placement of an EWS achieved hemostasis in 85% of cases and allowed for successful definitive intervention (89). Embolization with EWS has been described in the treatment of hemoptysis due to malignancy and bronchiectasis (90,91).

Vascular embolization

Originally described by Rémy *et al.* in 1974, BAE has become one of the first-line interventions for lifethreatening hemoptysis (92). BAE has been shown to be effective in hemoptysis of both benign and malignant etiologies, including tuberculosis, bronchiectasis, aspergilloma, pneumonia, cystic fibrosis, primary lung cancer, and metastatic disease (93-97). Ideally, it should be performed shortly after initial stabilization of the patient, bronchoscopic intervention to control bleeding, and subsequent MDCT. After achieving vascular access, an angiogram of the aortic arch and descending aorta is obtained to establish the bronchial arteries and visualize systemic collaterals, after which selective angiography of the abnormal bronchial arteries is obtained (*Figure 5*). If no abnormalities are identified in the bronchial circulation, then the non-bronchial systemic and pulmonary vessels can be sequentially interrogated to evaluate for sources of bleeding (98). Active extravasation of contrast can be infrequently seen, but abnormal characteristics of bronchial arteries including tortuosity, dilation, hypervascularity, shunts, and aneurysms can provide clues as to the culprit vessels.

Commonly used materials for embolization include gelatin sponge, poly-vinyl alcohol (PVA) particles, metallic coils, liquid embolic agents [i.e., n-butyl-2-cyanoacrylate (NBCA)], and non-absorbable microspherical particles (6,99). Gelatin sponge is one of the most widely used embolic materials due to cost and availability; however,

Author	Year	Number of patients	Volume of hemoptysis	Embolic material	Immediate success (%)	Recurrence (%)	Complication rate* (%)
Sweezey and Fellows	1990	25	>300 mL/day for 3 days	Gelatin	84	52	50
Mal et al.	1999	46	50–200 mL/day	Gelatin, microspheres, PVA, bucrylate	93.4	18	15.1
Shin <i>et al.</i>	2016	92	>200 mL/h or 600 mL/24 h	Gelatin, PVA, metallic coils	64	52	6
Han <i>et al.</i>	2019	84	>300 mL/24 h	Gelatin, PVA, metallic coils	82.1	23	0
Corr	2005	70	300 mL/24 h	Microspheres	87	13	8.5
Springer et al.	2018	30	>200 mL/24 h	PVA	93.8	10.6	13.3
Lu <i>et al.</i>	2016	126	>500 mL/24 h or 100 mL/episode	PVA	97.8	4.7	2.2
Garcia-Olivé <i>et al.</i>	2014	170	>200 mL/24 h or 100 mL/day for 3 days	Gelatin, PVA, microsphere, metallic coils	96	17.6	0.6
Kucukay et al.	2018	180	300–1,200 mL/24 h	Microspheres	91.9	8.1	5
Fruchter et al.	2015	52	300 mL/24 h	Microspheres	92	57.7	4.4
Chan et al.	2009	251	>200 mL/24 h	PVA	95.7	25.5	4.9
Chun and Belli	2010	50	-	PVA	86	28	6
Anuradha et al.	2012	58	>600 mL	PVA, gelatin, metallic coils, glue	93.1	55	48

Table 5 Outcome	es of bronchial art	erv embolization f	or severe hemoptysis
Table 5 Outcom	.5 Of Dionemai are	cry childon Lation i	or severe memoprysis

*, post-procedural complications include chest pain, dysphagia, TIA, paraplegia. PVA, poly-vinyl alcohol; TIA, transient ischemic attack.

the risk for recurrent bleeding may be increased due to its resorbability and risk for recanalization of the embolized artery (98,99). PVA and microspheres are nonabsorbable and may be less prone to recurrent bleeding. These particle sizes range from 250-700 micrometers in diameter; however, particles as large as 900 micrometers have been demonstrated to be safe (100). Use of NBCA may be technically challenging and carries a risk of distal vessel and incorrect target occlusion, the former of which may lead to tissue necrosis; however, use of this agent carries comparable efficacy when compared to standard embolic agents (101). Prior to embolization, it is important to detect any bronchial origin of the anterior spinal artery to exclude any possibility of post-embolization transverse myelitis, which is the most significant adverse effect of the procedure; however, the advent of super-selective microcatheter techniques has reduced the risk of this complication (6). Other more common adverse effects of BAE include transient chest pain and dysphagia, which can occur in 0.6–20% of cases (99,102,103).

The immediate success rate of BAE in treatment of

hemoptysis ranges from 73% to 100% (6,7,99). Rates of recurrent hemoptysis vary greatly in the literature and can range from 9% to 58% (104). In patients experiencing lifethreatening hemoptysis, immediate clinical success and recurrence rates are similar, ranging from 64% to 97.8% and 5% to 57% (12,94,100,101,105-117) (Table 5). Risk factors for recurrence include incomplete embolization, recanalization of the embolized artery, neo-vascularization, and progression of disease, especially when malignancy is the etiology. Early recurrence may more often be due to incomplete embolization, while late recurrence is more likely due to disease progression. Etiologies that have a greater association of recurrent bleeding include tumor, bronchiectasis, and aspergilloma (94,111,118). BAE can be performed as a stabilizing intervention prior to surgery. In a study of 32 patients with life-threatening hemoptysis due to extensive pulmonary tuberculosis, pre-surgical BAE was associated with shortened operative times, reduced intraoperative bleeding, and decreased post-operative complications (95). Conversely, in a study of 61 patients with life-threatening hemoptysis who underwent surgical

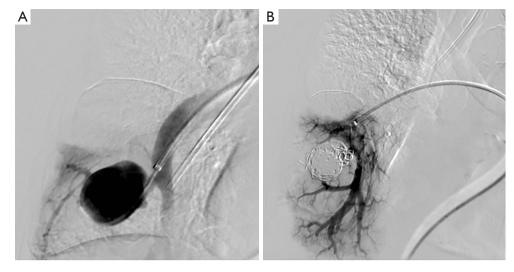

Figure 6 Pulmonary angiography and embolization of a pseudoaneurysm. (A) Large RLL pulmonary artery pseudoaneurysm; (B) postprocedure angiography after fibered coil embolization with exclusion of the saccular aneurysm and persistent flow with remaining branches of the RLL PA. RLL, right lower lobe; PA, pulmonary artery.

resection, Alexander demonstrated no significant difference in mortality or morbidity with or without BAE (119).

PA sources of hemoptysis are rare but can carry a high mortality. Endovascular PA occlusion provides a minimally invasive approach that may avoid the need for surgical intervention, which may carry a higher risk of mortality in emergent situations. Endovascular techniques for PA-related hemoptysis may be accomplished with the use of coils, ethylene vinyl alcohol, vascular plugs, glue, or graft stent placement (*Figure 6*). Stent placement is useful in situations where the lesion is proximal or the vessel must remain patent (120). Hemoptysis due to PA source is associated with PAP or PAA. Causes of PAP include necrotizing pneumonia, tuberculosis, mycetoma, vasculitis, or lung cancer, while PAAs may be congenital or idiopathic (121). On MDCTA imaging, PA-related hemoptysis may be associated with saccular dilation of the vessel, dilation of the vessel within the wall of tumor or cavity, irregularity of the artery wall, vessel truncation, and/or adjacent necrosis or cavitation (122). Complications of PA embolization or stent graft placement include pulmonary infarct, coil migration, and persistent blood flow inside the aneurysmal sac outside of the stent lumen (endoleak).

Within a series of 19 lung cancer patients presenting with hemoptysis of PA origin undergoing PA vascular occlusion, the immediate technical success was 73.6% (114). Krokidis reported 6 patients presenting with hemoptysis of greater than 300 mL per day and imaging findings of PAA or PAP who underwent emergent endovascular management. They noted a 100% immediate success rate; however, there was a 50% relapse rate (123). In a series of 7 patients with PArelated hemoptysis, use of N-butylcyanoacrylate glue had a technical success rate of 100% without major complications or recurrence. Use of glue as an embolic agent decreases the risk of migration compared to coil embolization. Multiple case reports demonstrate the success of endovascular occlusion for the treatment of PAP due to iatrogenic injury during placement of PA catheters (124,125).

Surgical intervention

Surgical management of life-threatening hemoptysis can be appropriate for patients with localized lesions (5). Operative intervention may carry a high mortality, with reported rates of 10–38%, largely due to patients having an underlying compromised respiratory system prior to surgery (9,126,127). The indications and eligibility for surgical intervention are not standardized; however, surgical management may provide definitive treatment for patients that have had recurrent hemoptysis after prior BAE or in patients with conditions associated with high risk of recurrence, including pulmonary aspergilloma. Surgical procedures include lobectomy, bi-lobectomy, and pneumonectomy, with lobectomy being the most common (126,128,129). Among 75 patients undergoing surgery for

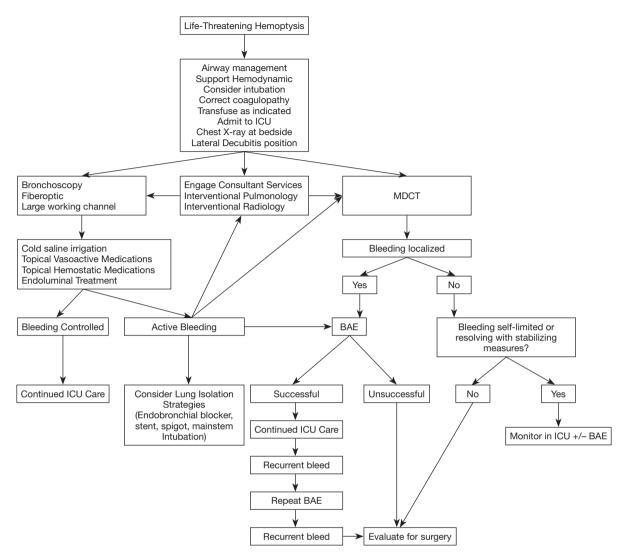

Figure 7 Suggested algorithm for management of life-threatening hemoptysis.

massive hemoptysis, those that underwent pneumonectomy had a two-fold increase in mortality compared to those who underwent lobectomy (130). Recurrence rates after surgical intervention are low and range between 4.2% to 6.2% (127,128,131). Post-operative complications include recurrent hemoptysis, persistent air leak, bronchopleural fistulae, empyema, prolonged mechanical ventilation, and tracheostomy.

Multidisciplinary approach and management algorithm for life-threatening hemoptysis

The optimal management of patients experiencing life-

threatening hemoptysis should involve careful coordination between physicians of several specialties. The specific diagnostic and management algorithms are dependent on the physicians' expertise and familiarity with the various treatment modalities as well as institutional capabilities. In patients experiencing life-threatening bleeding, early mobilization of resources and timely engagement of interventional radiology, pulmonology, and thoracic surgery consultations may improve morbidity and mortality. After medical stabilization, patients should undergo MDCT and subsequent consideration for BAE or surgical intervention. A proposed algorithm highlighting the key concepts is above (*Figure 7*).

Conclusions

Life-threatening hemoptysis carries high morbidity and mortality. The causes of hemoptysis are diverse, and the prevalence of various etiologies has shifted as medical therapies have advanced. Bronchoscopy brings a wide array of techniques to bear and can provide an important stabilizing measure. BAE is a first-line treatment at many institutions, but surgical intervention may play a role in select cases. The optimal strategy must employ a multidisciplinary approach for diagnosis and management.

Acknowledgments

Funding: None.

Footnote

Provenance and Peer Review: This article was commissioned by the Guest Editors (Jonathan S. Kurman, Ashutosh Sachdeva and Rahul Nanchal) for the series "Interventional Pulmonology in the Intensive Care Unit Environment" published in *Journal of Thoracic Disease*. The article has undergone external peer review.

Conflicts of Interest: All authors have completed the ICMJE uniform disclosure form (available at: http://dx. doi. org/10. 21037/jtd-19-3991). The series "Interventional Pulmonology in the Intensive Care Unit Environment" was commissioned by the editorial office without any funding or sponsorship. The authors have no other conflicts of interest to declare.

Ethical Statement: The authors are accountable for all aspects of the work in ensuring that questions related to the accuracy or integrity of any part of the work are appropriately investigated and resolved.

Open Access Statement: This is an Open Access article distributed in accordance with the Creative Commons Attribution-NonCommercial-NoDerivs 4.0 International License (CC BY-NC-ND 4.0), which permits the non-commercial replication and distribution of the article with the strict proviso that no changes or edits are made and the original work is properly cited (including links to both the formal publication through the relevant DOI and the license). See: https://creativecommons.org/licenses/by-nc-nd/4.0/.

References

- Amirana M, Frater R, Tirschwell P, et al. An Aggressive Surgical Approach to Significant Hemoptysis in Patients with Pulmonary Tuberculosis. Am Rev Respir Dis 1968;97:187-92.
- Corey R, Hla KM. Major and Massive Hemoptysis: Reassessment of Conservative Management. Am J Med Sci 1987;294:301-9.
- 3. Ibrahim WH. Massive haemoptysis: the definition should be revised. Eur Respir J 2008;32:1131-2.
- 4. Lordan JL. The pulmonary physician in critical care * Illustrative case 7: Assessment and management of massive haemoptysis. Thorax 2003;58:814-9.
- Susanto I. Managing a Patient with Hemoptysis: J Bronchol 2002;9:40-5.
- Walker CM, Rosado-de-Christenson ML, Martínez-Jiménez S, et al. Bronchial Arteries: Anatomy, Function, Hypertrophy, and Anomalies. Radiographics 2015;35:32-49.
- Ittrich H, Bockhorn M, Klose H, et al. The Diagnosis and Treatment of Hemoptysis. Dtsch Arztebl Int 2017;114:371-81.
- 8. Crocco JA, Rooney JJ, Fankushen DS, et al. Massive hemoptysis. Arch Intern Med 1968;121:495-8.
- Endo S, Otani S, Saito N, et al. Management of massive hemoptysis in a thoracic surgical unit. Eur J Cardiothorac Surg 2003;23:467-72.
- 10. Ong TH, Eng P. Massive hemoptysis requiring intensive care. Intensive Care Med 2003;29:317-20.
- Abdulmalak C, Cottenet J, Beltramo G, et al. Haemoptysis in adults: a 5-year study using the French nationwide hospital administrative database. Eur Respir J 2015;46:503-11.
- 12. Chan VL, So LKY, Lam JYM, et al. Major haemoptysis in Hong Kong: aetiologies, angiographic findings and outcomes of bronchial artery embolisation. Int J Tuberc Lung Dis 2009;13:1167-73.
- Hirshberg B, Biran I, Glazer M, et al. Hemoptysis: Etiology, Evaluation, and Outcome in a Tertiary Referral Hospital. Chest 1997;112:440-4.
- Garcia-Olivé I, Fiz JA, Sanz-Santos J, et al. Association of Influenza-Like Illness and Climatic Parameters With Hemoptysis. Respir Care 2014;59:1726-30.
- Bhalla A, Pannu A, Suri V. Etiology and outcome of moderate-to-massive hemoptysis: Experience from a tertiary care center of North India. Int J Mycobacteriol

Charya et al. Management of life-threatening hemoptysis

2017;6:307.

- 16. Abal AT, Nair PC, Cherian J. Haemoptysis: aetiology, evaluation and outcome--a prospective study in a thirdworld country. Respir Med 2001;95:548-52.
- Vanni S, Bianchi S, Bigiarini S, et al. Management of patients presenting with haemoptysis to a Tertiary Care Italian Emergency Department: the Florence Haemoptysis Score (FLHASc). Intern Emerg Med 2018;13:397-404.
- Johnston H. Changing spectrum of hemoptysis. Underlying causes in 148 patients undergoing diagnostic flexible fiberoptic bronchoscopy. Arch Intern Med 1989;149:1666-8.
- Johnson JL. Manifestations of hemoptysis: How to manage minor, moderate, and massive bleeding. Postgrad Med 2002;112:101-6, 108-9, 113.
- Haj-Yahia S, Sbaih M, Bali K, et al. Case report and management approach in idiopathic pulmonary arteries aneurysm. J Cardiothorac Surg 2018;13:110.
- Hakim A, Bazan IS, Sanogo ML, et al. Pulmonary artery pseudoaneurysm causing massive hemoptysis in hyperimmunoglobulin E syndrome: a case report. BMC Pulm Med 2019;19:34.
- 22. Sbano H, Mitchell AW, Ind PW, et al. Peripheral Pulmonary Artery Pseudoaneurysms and Massive Hemoptysis. AJR Am J Roentgenol 2005;184:1253-9.
- 23. Ference BA, Shannon TM, White RI, et al. Life-Threatening Pulmonary Hemorrhage With Pulmonary Arteriovenous Malformations and Hereditary Hemorrhagic Telangiectasia. Chest 1994;106:1387-90.
- Mall S, Sharma RK, Prajapat D, et al. Hemoptysis: Beyond routine chest computed tomography and bronchoscopy. Lung India 2017;34:368.
- Halefoglu AM. Rendu-Osler-Weber syndrome presenting with pulmonary arteriovenous fistula. Australas Radiol 2005;49:242-5.
- Gershman E, Guthrie R, Swiatek K, et al. Management of hemoptysis in patients with lung cancer. Ann Transl Med 2019;7:358.
- 27. Razazi K, Parrot A, Khalil A, et al. Severe haemoptysis in patients with nonsmall cell lung carcinoma. Eur Respir J 2015;45:756-64.
- Quadrelli S, Dubinsky D, Solis M, et al. Immune diffuse alveolar hemorrhage: Clinical presentation and outcome. Respir Med 2017;129:59-62.
- Weiss SM, Hert RC, Gianola FJ, et al. Complications of Fiberoptic Bronchoscopy in Thrombocytopenic Patients. Chest 1993;104:1025-8.
- 30. Papin TA, Lynch JP, Weg JG. Transbronchial Biopsy in

the Thrombocytopenic Patient. Chest 1985;88:549-52.

- Goto K, Endo M, Kusumoto M, et al. Bevacizumab for non-small-cell lung cancer: A nested case control study of risk factors for hemoptysis. Cancer Sci 2016;107:1837-42.
- Cho YJ, Murgu SD, Colt HG. Bronchoscopy for bevacizumab-related hemoptysis. Lung Cancer 2007;56:465-8.
- Plantier L, Mal H, Brugière O, et al. Hemoptysis in Lung Transplant Recipients. Chest 2006;129:1715-8.
- Serifoglu I, Er Dedekarginoglu B, Ayvazoglu Soy EH, et al. Causes of Hemoptysis in Renal Transplant Patients. Exp Clin Transplant 2018;16 Suppl 1:70-4.
- Harrison M, Cowan S, Cavarocchi N, et al. Massive haemoptysis on veno-arterial extracorporeal membrane oxygenation. Eur J Cardiothorac Surg 2012;42:587-9.
- Savale L, Parrot A, Khalil A, et al. Cryptogenic Hemoptysis: From a Benign to a Life-threatening Pathologic Vascular Condition. Am J Respir Crit Care Med 2007;175:1181-5.
- Ando T, Kawashima M, Masuda K, et al. Clinical and Angiographic Characteristics of 35 Patients With Cryptogenic Hemoptysis. Chest 2017;152:1008-14.
- Kervancioglu S, Bayram N, Gelebek Yilmaz F, et al. Radiological Findings and Outcomes of Bronchial Artery Embolization in Cryptogenic Hemoptysis. J Korean Med Sci 2015;30:591.
- Herth F, Ernst A, Becker HD. Long-term Outcome and Lung Cancer Incidence in Patients With Hemoptysis of Unknown Origin. Chest 2001;120:1592-4.
- 40. Ong ZY, Chai H, How C, et al. A simplified approach to haemoptysis. Singapore Med J 2016;57:415-8.
- Sakr L, Dutau H. Massive Hemoptysis: An Update on the Role of Bronchoscopy in Diagnosis and Management. Respiration 2010;80:38-58.
- Gagnon S, Quigley N, Dutau H, et al. Approach to Hemoptysis in the Modern Era. Can Respir J 2017;2017:1565030.
- Håkanson E, Konstantinov IE, Fransson SG, et al. Management of life-threatening haemoptysis. Br J Anaesth 2002;88:291-5.
- 44. Campos JH. Devices for Lung Isolation Used by Anesthesiologists with Limited Thoracic Experience: Comparison of Double-Lumen Endotracheal Tube, Univent Torque Control Blocker, and Arndt Wire-Guided Endobronchial Blocker. Anesthesiology 2006;104:261-6, discussion 5A.
- 45. Jeudy J, Khan A, Mohammed TL, et al. ACR Appropriateness Criteria® Hemoptysis. J Thorac Imaging

Journal of Thoracic Disease, Vol 13, No 8 August 2021

2010;25:W67-9.

- 46. Khalil A, Fartoukh M, Tassart M, et al. Role of MDCT in Identification of the Bleeding Site and the Vessels Causing Hemoptysis. AJR Am J Roentgenol 2007;188:W117-25.
- McGuinness G, Beacher JR, Harkin TJ, et al. Hemoptysis: Prospective High-Resolution CT/Bronchoscopic Correlation. Chest 1994;105:1155-62.
- 48. Revel MP, Fournier LS, Hennebicque AS, et al. Can CT Replace Bronchoscopy in the Detection of the Site and Cause of Bleeding in Patients with Large or Massive Hemoptysis? AJR Am J Roentgenol 2002;179:1217-24.
- 49. Yoon YC, Lee KS, Jeong YJ, et al. Hemoptysis: Bronchial and Nonbronchial Systemic Arteries at 16-Detector Row CT1. Radiology 2005;234:292-8.
- Bruzzi JF, Rémy-Jardin M, Delhaye D, et al. Multi-Detector Row CT of Hemoptysis. Radiographics 2006;26:3-22.
- Larici AR, Franchi P, Occhipinti M, et al. Diagnosis and management of hemoptysis. Diagn Interv Radiol 2014;20:299-309.
- Ponnuswamy I, Sankaravadivelu ST, Maduraimuthu P, et al. 64-detector row CT evaluation of bronchial and nonbronchial systemic arteries in life-threatening haemoptysis. Br J Radiol 2012;85:e666-72.
- 53. Hayes D, Winkler MA, Kirkby S, et al. Preprocedural Planning with Prospectively Triggered Multidetector Row CT Angiography Prior to Bronchial Artery Embolization in Cystic Fibrosis Patients with Massive Hemoptysis. Lung 2012;190:221-5.
- Torbiarczyk JM, Sobczak PA, Torbiarczyk KK, et al. Is bronchoscopy always justified in diagnosis of haemoptysis? Adv Respir Med 2018;86:13-6.
- 55. Hsiao EI, Kirsch CM, Kagawa FT, et al. Utility of Fiberoptic Bronchoscopy Before Bronchial Artery Embolization for Massive Hemoptysis. AJR Am J Roentgenol 2001;177:861-7.
- Haponik EF, Chin R. Hemoptysis: Clinicians' Perspectives. Chest 1990;97:469-75.
- Conlan AA, Hurwitz SS. Management of massive haemoptysis with the rigid bronchoscope and cold saline lavage. Thorax 1980;35:901-4.
- Breuer HW, Charchut S, Worth H, et al. Endobronchial versus intravenous application of the vasopressin derivative glypressin during diagnostic bronchoscopy. Eur Respir J 1989;2:225-8.
- Tüller C, Tüller D, Tamm M, et al. Hemodynamic Effects of Endobronchial Application of Ornipressin versus Terlipressin. Respiration 2004;71:397-401.

- 60. Pea L, Roda L, Boussaud V, et al. Desmopressin Therapy for Massive Hemoptysis Associated with Severe Leptospirosis. Am J Respir Crit Care Med 2003;167:726-8.
- 61. Bilton D, Webb AK, Foster H, et al. Life threatening haemoptysis in cystic fibrosis: an alternative therapeutic approach. Thorax 1990;45:975-6.
- 62. Düpree HJ, Lewejohann JC, Gleiss J, et al. Fiberoptic Bronchoscopy of Intubated Patients with Life-threatening Hemoptysis. World J Surg 2001;25:104-7.
- Khoo KL, Lee P, Mehta AC. Endobronchial Epinephrine: Confusion Is in the Air. Am J Respir Crit Care Med 2013;187:1137-8.
- 64. Morice RC, Ece T, Ece F, et al. Endobronchial Argon Plasma Coagulation for Treatment of Hemoptysis and Neoplastic Airway Obstruction. Chest 2001;119:781-7.
- Tremblay A, Marquette CH. Endobronchial Electrocautery and Argon Plasma Coagulation: A Practical Approach. Can Respir J 2004;11:305-10.
- Dumon JF, Reboud E, Garbe L, et al. Treatment of Tracheobronchial Lesions by Laser Photoresection. Chest 1982;81:278-84.
- Edmondstone WM, Nanson EM, Woodcock AA, et al. Life threatening haemoptysis controlled by laser photocoagulation. Thorax 1983;38:788-9.
- Tsukamoto T, Sasaki H, Nakamura H. Treatment of Hemoptysis Patients by Thrombin and Fibrinogen-Thrombin Infusion Therapy Using a Fiberoptic Bronchoscope. Chest 1989;96:473-6.
- 69. de Gracia J, de la Rosa D, Catalán E, et al. Use of endoscopic fibrinogen-thrombin in the treatment of severe hemoptysis. Respir Med 2003;97:790-5.
- Bense L. Intrabronchial Selective Coagulative Treatment of Hemoptysis. Chest 1990;97:990-6.
- 71. Dunn CJ, Goa KL. Tranexamic Acid: A Review of its Use in Surgery and Other Indications. Drugs 1999;57:1005-32.
- 72. Roberts I. Tranexamic acid in trauma: how should we use it? J Thromb Haemost 2015;13:S195-9.
- Moen CA, Burrell A, Dunning J. Does tranexamic acid stop haemoptysis?: Table 1: Interact Cardiovasc Thorac Surg 2013;17:991-4.
- Tscheikuna J, Chvaychoo B, Naruman C, et al. Tranexamic acid in patients with hemoptysis. J Med Assoc Thai 2002;85:399-404.
- 75. Prutsky G, Domecq JP, Salazar CA, et al. Antifibrinolytic therapy to reduce haemoptysis from any cause. Cochrane Database Syst Rev 2016;11:CD008711.
- 76. Bellam BL, Dhibar DP, Suri V, et al. Efficacy of tranexamic

Charya et al. Management of life-threatening hemoptysis

acid in haemoptysis: A randomized, controlled pilot study. Pulm Pharmacol Ther 2016;40:80-3.

- 77. Márquez-Martín E, Vergara DG, Martín-Juan J, et al. Endobronchial Administration of Tranexamic Acid for Controlling Pulmonary Bleeding: A Pilot Study. J Bronchology Interv Pulmonol 2010;17:122-5.
- Zamani A. Bronchoscopic intratumoral injection of tranexamic acid to prevent excessive bleeding during multiple forceps biopsies of lesions with a high risk of bleeding: a prospective case series. BMC Cancer 2014;14:143.
- Fekri MS, Hashemi-Bajgani SM, Shafahi A, et al. Comparing Adrenaline with Tranexamic Acid to Control Acute Endobronchial Bleeding: A Randomized Controlled Trial. Iran J Med Sci 2017;42:129-35.
- Segrelles Calvo G, De Granda-Orive I, López Padilla D. Inhaled Tranexamic Acid as an Alternative for Hemoptysis Treatment. Chest 2016;149:604.
- Kinoshita T, Ohbe H, Matsui H, et al. Effect of tranexamic acid on mortality in patients with haemoptysis: a nationwide study. Crit Care 2019;23:347.
- Feloney JP, Balchum OJ. Repeated Massive Hemoptysis. Chest 1978;74:683-5.
- Kato R, Sawafuji M, Kawamura M, et al. Massive Hemoptysis Successfully Treated by Modified Bronchoscopic Balloon Tamponade Technique. Chest 1996;109:842-3.
- Saw EC, Gottlieb LS, Yokoyama T, et al. Flexible Fiberoptic Bronchoscopy and Endobronchial Tamponade in the Management of Massive Hemoptysis. Chest 1976;70:589-91.
- Correia S, Dionísio J, Duro da Costa JJ. Modified Technique of Endobronchial Balloon Tamponade for Persistent Hemoptysis. J Bronchology Interv Pulmonol 2014;21:361-5.
- Ryu C, Boffa D, Bramley K, et al. A novel endobronchial approach to massive hemoptysis complicating silicone Y-stent placement for tracheobronchomalacia: A case report. Medicine (Baltimore) 2018;97:e9980.
- Xu W, Wang H, He H, et al. Massive haemoptysis from right middle lobe bronchus managed by customized silicon stents. Respirol Case Rep 2019;7:e00418.
- Dutau H, Palot A, Haas A, et al. Endobronchial Embolization with a Silicone Spigot as a Temporary Treatment for Massive Hemoptysis. Respiration 2006;73:830-2.
- Bylicki O, Vandemoortele T, Laroumagne S, et al. Temporary Endobronchial Embolization with Silicone

Spigots for Moderate Hemoptysis: A Retrospective Study. Respiration 2012;84:225-30.

- 90. Adachi T, Ogawa K, Yamada N, et al. Bronchial occlusion with Endobronchial Watanabe Spigots for massive hemoptysis in a patient with pulmonary Mycobacterium avium complex infection. Respir Investig 2016;54:121-4.
- 91. Coiffard B, Laroumagne S, Plojoux J, et al. Endobronchial Occlusion for Massive Hemoptysis With a Guidewireassisted Custom-made Silicone Spigot: A New Technique. J Bronchology Interv Pulmonol 2014;21:366-8.
- Rémy J, Voisin C, Dupuis C, et al. Treatment of hemoptysis by embolization of the systemic circulation. Ann Radiol (Paris) 1974;17:5-16.
- 93. Chen J, Chen L, Liang ZX, et al. Immediate and Longterm Results of Bronchial Artery Embolization for Hemoptysis Due to Benign Versus Malignant Pulmonary Diseases. Am J Med Sci 2014;348:204-9.
- 94. Shin B, Koh WJ, Shin SW, et al. Outcomes of Bronchial Artery Embolization for Life-Threatening Hemoptysis in Patients with Chronic Pulmonary Aspergillosis. PLoS One 2016;11:e0168373.
- Chen G, Zhong FM, Xu XD, et al. Efficacy of regional arterial embolization before pleuropulmonary resection in 32 patients with tuberculosis-destroyed lung. BMC Pulm Med 2018;18:156.
- 96. Okuda K, Masuda K, Kawashima M, et al. Bronchial artery embolization to control hemoptysis in patients with Mycobacterium avium complex. Respir Investig 2016;54:50-8.
- Flight WG, Barry PJ, Bright-Thomas RJ, et al. Outcomes Following Bronchial Artery Embolisation for Haemoptysis in Cystic Fibrosis. Cardiovasc Intervent Radiol 2017;40:1164-8.
- Yoon W, Kim JK, Kim YH, et al. Bronchial and Nonbronchial Systemic Artery Embolization for Lifethreatening Hemoptysis: A Comprehensive Review. RadioGraphics 2002;22:1395-409.
- 99. Sopko DR, Smith TP. Bronchial Artery Embolization for Hemoptysis. Semin Intervent Radiol 2011;28:48-62.
- 100.Kucukay F, Topcuoglu OM, Alpar A, et al. Bronchial Artery Embolization with Large Sized (700-900 μm) Trisacryl Microspheres (Embosphere) for Massive Hemoptysis: Long-Term Results (Clinical Research). Cardiovasc Intervent Radiol 2018;41:225-30.
- 101.Baltacio lu F, Çim it NÇ, Bostanci K, et al. Transarterial microcatheter glue embolization of the bronchial artery for life-threatening hemoptysis: Technical and clinical results. Eur J Radiol 2010;73:380-4.

5156

Journal of Thoracic Disease, Vol 13, No 8 August 2021

- 102.Kim YG, Yoon HK, Ko GY, et al. Long-term effect of bronchial artery embolization in Korean patients with haemoptysis. Respirology 2006;11:776-81.
- 103. Lee MK, Kim SH, Yong SJ, et al. Moderate hemoptysis: recurrent hemoptysis and mortality according to bronchial artery embolization: The prognosis of moderate hemoptysis. Clin Respir J 2015;9:53-64.
- 104. Panda A, Bhalla AS, Goyal A. Bronchial artery embolization in hemoptysis: a systematic review. Diagn Interv Radiol 2017;23:307-17.
- 105.Sweezey NB, Fellows KE. Bronchial Artery Embolization for Severe Hemoptysis in Cystic Fibrosis. Chest 1990;97:1322-6.
- 106.Mal H, Rullon I, Mellot F, et al. Immediate and Longterm Results of Bronchial Artery Embolization for Life-Threatening Hemoptysis. Chest 1999;115:996-1001.
- 107. Han K, Yoon KW, Kim JH, et al. Bronchial Artery Embolization for Hemoptysis in Primary Lung Cancer: A Retrospective Review of 84 Patients. J Vasc Interv Radiol 2019;30:428-34.
- 108. Corr PD. Bronchial Artery Embolization for Life-Threatening Hemoptysis Using Tris-Acryl Microspheres: Short-Term Result. Cardiovasc Intervent Radiol 2005;28:439-41.
- 109. Springer DM. The effectiveness of bronchial artery embolisation in patients with haemoptysis. Adv Respir Med 2018;86:220-6.
- 110. Fruchter O, Schneer S, Rusanov V, et al. Bronchial artery embolization for massive hemoptysis: Long-term followup. Asian Cardiovasc Thorac Ann 2015;23:55-60.
- 111.Pei R, Zhou Y, Wang G, et al. Outcomes of Bronchial Artery Embolization for Life-Threatening Hemoptysis Secondary to Tuberculosis. PLoS One 2014;9:e115956.
- 112.Lu GD, Zu QQ, Liu XL, et al. Embolisation for lifethreatening haemoptysis complicated by systemic arterypulmonary circulation shunts. Int J Tuberc Lung Dis 2016;20:276-81.
- 113. Wong ML, Szkup P, Hopley MJ. Percutaneous Embolotherapy for Life-Threatening Hemoptysis. Chest 2002;121:95-102.
- 114. Marcelin C, Soussan J, Desmots F, et al. Outcomes of Pulmonary Artery Embolization and Stent Graft Placement for the Treatment of Hemoptysis Caused by Lung Tumors. J Vasc Interv Radiol 2018;29:975-80.
- 115.Lee SH, Hahn ST, Choi BG. Transcatheter arterial embolization for massive hemoptysis in patients with coal

workers' pneumoconiosis: an 11-year experience. Acta Radiol 2008;49:26-31.

- 116. Chun JY, Belli AM. Immediate and long-term outcomes of bronchial and non-bronchial systemic artery embolisation for the management of haemoptysis. Eur Radiol 2010;20:558-65.
- 117. Anuradha C, Shyamkumar N, Vinu M, et al. Outcomes of Bronchial Artery Embolization for Life-Threatening Hemoptysis Due to Tuberculosis and Post-Tuberculosis Sequelae. Diagn Interv Radiol 2012;18:96-101.
- 118. Garcia-Olivé I, Sanz-Santos J, Centeno C, et al. Predictors of Recanalization in Patients With Life-Threatening Hemoptysis Requiring Artery Embolization. Arch Bronconeumol 2014;50:51-6.
- 119. Alexander GR. A retrospective review comparing the treatment outcomes of emergency lung resection for massive haemoptysis with and without preoperative bronchial artery embolization. Eur J Cardiothorac Surg 2014;45:251-5.
- 120.Khalil A, Fedida B, Parrot A, et al. Severe hemoptysis: From diagnosis to embolization. Diagn Interv Imaging 2015;96:775-88.
- 121.Pelage JP, El Hajjam M, Lagrange C, et al. Pulmonary Artery Interventions: An Overview. RadioGraphics 2005;25:1653-67.
- 122. Khalil A, Parrot A, Nedelcu C, et al. Severe Hemoptysis of Pulmonary Arterial Origin. Chest 2008;133:212-9.
- 123.Krokidis M, Spiliopoulos S, Ahmed I, et al. Emergency Endovascular Management of Pulmonary Artery Aneurysms and Pseudoaneurysms for the Treatment of Massive Haemoptysis. Hellenic J Cardiol 2014;55:204-10.
- 124. Melão F, Lopes R, Rodrigues RA, et al. Massive hemoptysis as an unusual complication of right heart catheterization: Successful treatment with percutaneous stent. Rev Port Cardiol 2016;35:235.e1-235.e4.
- 125. Rudziński PN, Henzel J, Dzielińska Z, et al. Pulmonary artery rupture as a complication of Swan-Ganz catheter application. Diagnosis and endovascular treatment: a single centre's experience. Postepy Kardiol Interwencyjnej 2016;12:135-9.
- 126. Ayed A. Pulmonary resection for massive hemoptysis of benign etiology. Eur J Cardiothorac Surg 2003;24:689-93.
- 127.Kiral H, Evman S, Tezel C, et al. Pulmonary Resection in the Treatment of Life-Threatening Hemoptysis. Ann Thorac Cardiovasc Surg 2015;21:125-31.
- 128. Brik A, Salem AM, Shoukry A, et al. Surgery for

Charya et al. Management of life-threatening hemoptysis

hemoptysis in various pulmonary tuberculous lesions: a prospective study. Interact Cardiovasc Thorac Surg 2011;13:276-9.

129. Zhang Y, Chen C, Jiang G. Surgery of massive hemoptysis in pulmonary tuberculosis: Immediate and long-term outcomes. J Thorac Cardiovasc Surg 2014;148:651-6.

Cite this article as: Charya AV, Holden VK, Pickering EM. Management of life-threatening hemoptysis in the ICU. J Thorac Dis 2021;13(8):5139-5158. doi: 10.21037/jtd-19-3991

- 130. Garzon AA, Gourin A. Surgical Management of Massive Hemoptysis: A Ten-year Experience. Ann Surg 1978;187:267-71.
- 131. Andréjak C, Parrot A, Bazelly B, et al. Surgical Lung Resection for Severe Hemoptysis. Ann Thorac Surg 2009;88:1556-65.

5158